



---

<https://doi.org/10.15446/cr.v6n2.83824>

## CONGENITAL HYPEREXTENSION DEFORMITY OF THE KNEES DUE TO ARTHROGRYPOSIS MULTIPLEX CONGENITA? CASE REPORT

**Keywords:** Arthrogryposis; Infant, Newborn, Diseases; Contracture; Rehabilitation.

**Palabras clave:** Artrogriposis; Enfermedades del recién nacido; Contractura; Rehabilitación.

---

Paola Andrea Romero-Campiño

Liliana Sandoval-Tristancho

María Camila Jaramillo

Anna Claici

Pontificia Universidad Javeriana  
- Faculty of Medicine - Department of Pediatrics -  
Research Student group for Neonatal Infectious  
Diseases - Bogotá D.C. - Colombia.

Lina Paola Montaña-Jiménez

Pontificia Universidad Javeriana  
- Faculty of Medicine - Department of Pediatrics -  
Research Student group for Neonatal Infectious  
Diseases - Bogotá D.C. - Colombia.  
Hospital Universitario San Ignacio  
- Neonatal Intensive Care Unit -  
Bogotá D.C. - Colombia.

**Corresponding author**

Lina Paola Montaña-Jiménez.  
Neonatal Intensive Care Unit,  
Hospital Universitario San Ignacio.  
Bogotá D.C. Colombia.  
Email: [lpmontanaj@husi.org.co](mailto:lpmontanaj@husi.org.co).

## ABSTRACT

**Introduction:** Arthrogryposis multiplex congenita is a disorder characterized by non-progressive joint contractures. It has an estimated prevalence of 1 in every 3 000-5 000 live births, with the same male-to-female ratio.

**Case presentation:** This is the case of a male newborn with adequate prenatal care checkup appointments, who presented with a congenital deformity of the lower limbs. On physical examination, he had hyperextension of the knees (passive flexion of 20° in the left leg and 30° in the right leg), and painful active movement. On admission, peripheral pulses had good intensity, and adequate distal perfusion was found. Barlow and Ortolani maneuvers were negative, and no midline lesions were observed in the spine. The patient was diagnosed with arthrogryposis multiplex congenita and received multidisciplinary treatment to avoid early morbidity and mortality.

**Conclusion:** To attain satisfactory clinical development in patients with arthrogryposis, it is essential to have a high level of antenatal suspicion, as well as appropriate prenatal checkups. All this allows for proper management, minimizing diagnostic errors, avoiding unnecessary procedures, and performing effective and timely treatment with outstanding results.

## RESUMEN

**Introducción.** La artrogriposis múltiple congénita es un desorden caracterizado por contracturas articulares no progresivas y que tiene una prevalencia estimada de 1 caso por cada 3 000-5 000 nacidos vivos con igual proporción entre géneros.

**Presentación del caso.** Paciente masculino recién nacido con adecuados controles prenatales, quien al nacimiento presentó deformidad en miembros inferiores debido a hiperextensión de las rodillas (flexión pasiva de 20° en pierna izquierda y 30° en pierna derecha) que provocaba dolor a la movilización activa. Al ingreso se registró perfusión distal adecuada y pulsos periféricos simétricos y de buena intensidad; las maniobras de Ortolani y Barlow fueron negativas y no se evidenciaron lesiones en la línea media del dorso. El paciente fue diagnosticado con artrogriposis múltiple congénita y recibió tratamiento multidisciplinario que evitó morbi-mortalidad temprana.

**Conclusión.** La sospecha prenatal, el examen físico exhaustivo y el diagnóstico diferencial son de vital importancia para lograr una evolución clínica satisfactoria en la artrogriposis múltiple congénita; con esto es posible hacer un manejo adecuado, minimizar los errores diagnósticos, evitar procedimientos innecesarios y realizar un tratamiento efectivo y oportuno con excelentes resultados.

## INTRODUCTION

The term arthrogryposis is derived from the Greek words “*arthron*” (joint) and “*gryposis*” (hooking). Arthrogryposis multiplex congenita (AMC) is a multifactorial and heterogeneous disorder characterized by non-progressive joint contractures involving at least two joints; this condition can be recognized at birth. (1)

AMC has an estimated prevalence of 1 case per every 3 000-5 000 live births, with the same male-to-female ratio. There are multiple types of AMCs, and most of them have a genetic origin; likewise, there are isolated cases or cases derived from environmental causes. (2,3) The exact etiology of this disorder is not clear yet; however, it has been established that any situation, whether maternal or fetal, that leads to decreased fetal movement can produce contractures and progress to deformity. In view of the unusual nature of the pathology, this paper reports the case of a newborn with AMC who received multidisciplinary treatment and had an early and adequate outcome.

## CASE PRESENTATION

Newborn male patient, from non-consanguineous parents, product of a second pregnancy with low obstetric risk, and with adequate prenatal care checkup appointments, who presented a lower limb deformity at birth. The mother was 27 years old, had a high school diploma, worked as a baker, was enrolled in a health promotion entity through the contributory scheme, lived in a middle-income household and had a history of ectopic pregnancy. She did not have gestational diabetes, nor TORCH infections (Table 1), and the ultrasound scans were normal and showed no data suggesting malformations.

Table 1. TORCH panel test results during pregnancy.

Test	Term of pregnancy	Result
HIV	1, 2, 3	Negative
IgG Toxoplasma	1	Positive
IgM Toxoplasma	1, 3	Negative
IgM Rubella	1	Negative
Antichagas	1	Negative
TPPA	1, 2, 3	Negative
HBsAg	1	Negative

HIV: human immunodeficiency virus; IgG: immunoglobulin G; IgM: immunoglobulin M; HBsAg: Hepatitis B surface antigen; TPPA: *Treponema pallidum* particle agglutination test.  
Source: Own elaboration.

At 35.6 weeks of pregnancy, as calculated by first trimester ultrasound measurement, the mother had a rupture of membranes for less than 18 hours, so she received antibiotic prophylaxis with ampicillin and labor was induced with oxytocin. The patient was born vaginally with cephalic presentation and difficult extraction that did not require using assisted vaginal delivery; he was transferred to the neonatal intensive care unit for neonatal resuscitation with supplementary oxygen.

Physical examination at birth found gestational age of 36 weeks according to Ballard's test, weight of 2 670gr (suitable for gestational age according to intergrowth), length of 49cm and head circumference of 31cm. A hyperextension deformity of the knees (passive flexion of 20° in the left leg and 30° in the right leg) was observed in the lower limbs, causing pain on movement (Figure 1). Similarly, retractile left testicle, adequate distal perfusion and symmetrical peripheral pulses of good intensity were documented. Ortolani and Barlow maneuvers were negative, and no midline injuries were evident. The patient was hospitalized with initial clinical suspicion of AMC; congenital knee dislocation was considered as a differential diagnosis.

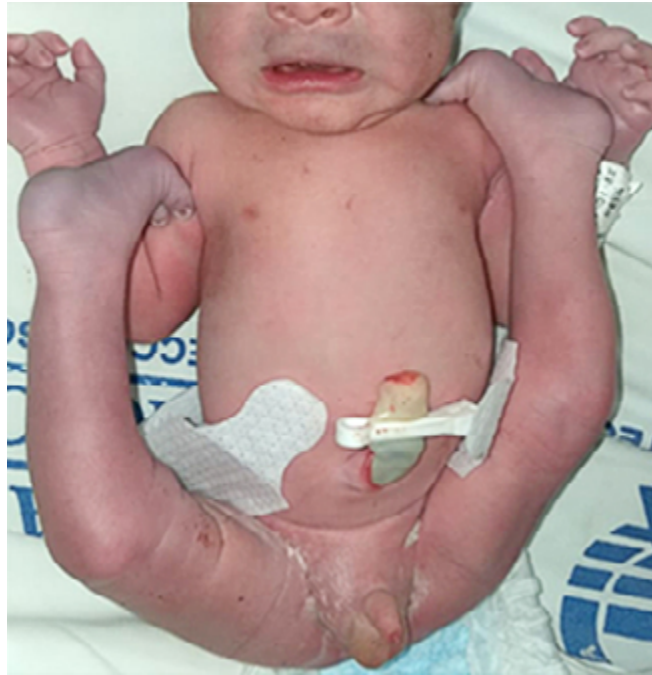

**Figure 1. Newborn patient with hyperextended knees.**

Source: Document obtained during the study.

During the hospital stay, a pelvis X-ray was taken, showing flattening and bilateral increase in acetabular tilt angles with partial discovery

of the femoral diaphysis and no ossification of the proximal femoral nuclei; the morphology of the iliac wings was normal (Figure 2).

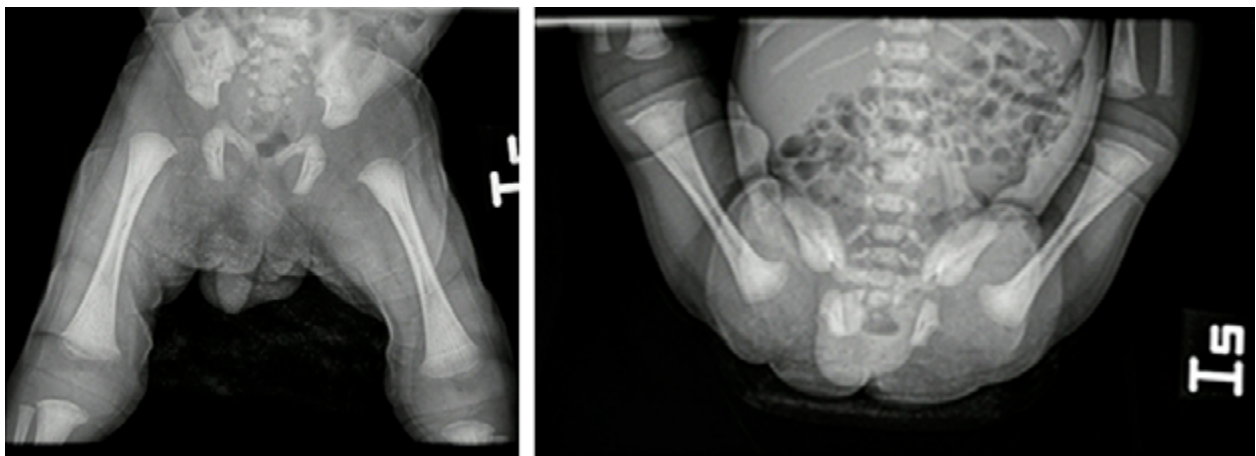

**Figure 2. Pelvis x-ray in newborn with hyperextension of the knees.**

Source: Document obtained during the study.

Given these results, a neurological examination was performed, and normal findings were observed. This suggested that this condition could be caused by either of the two main types of AMC: amyoplasia or distal arthrogryposis. (4)

The patient was discharged at five days of life. Outpatient checkups included assessment by the pediatric neurology service, which requested auditory evoked potential test and electromyography of the four lower limbs that yielded normal results and reported no complications or adverse events. Similarly, the pediatric orthopedics service did a follow-up of the case and performed a dynamic ultrasound which ruled out congenital hip dislocation.

Physical therapy was indicated as the only treatment. Activities at home consisted of stretching each contracted joint in 2 repetitions of 30 seconds after the bath, when the baby was more relaxed or when the baby was being fed. The baby's neck had to be stretched in bilateral flexion and left rotation using toys or the parents' faces to get his attention and make him turn his head to the left; the patient evolved favorably. These exercises were also reinforced by using splints on the joints during naps and before the child fell asleep at night. Moreover, parents could also put the baby in supine position on their legs and then switch to prone position or emphasize the extension of the neck while sitting and leaning forward at the edge of the parents' knees. The parents were also informed about the possibility that their child could develop scoliosis due to decreased asymmetric muscle strength, stressing the importance of frequent spinal screening for the same reason. (5)

At the time of writing this report, the patient had achieved almost full recovery of the motion of the arches in both hips and knees (Figure 3). This leads to think that his rehabilitation was easier because the somatopic arrangement in the cerebral cortex is less affected due to

the isolated involvement of the lower limbs, as opposed to the typical presentation in the four limbs. The patient had a normal karyotype report and no further molecular studies were requested, nor was a muscle biopsy performed since his general condition improved.

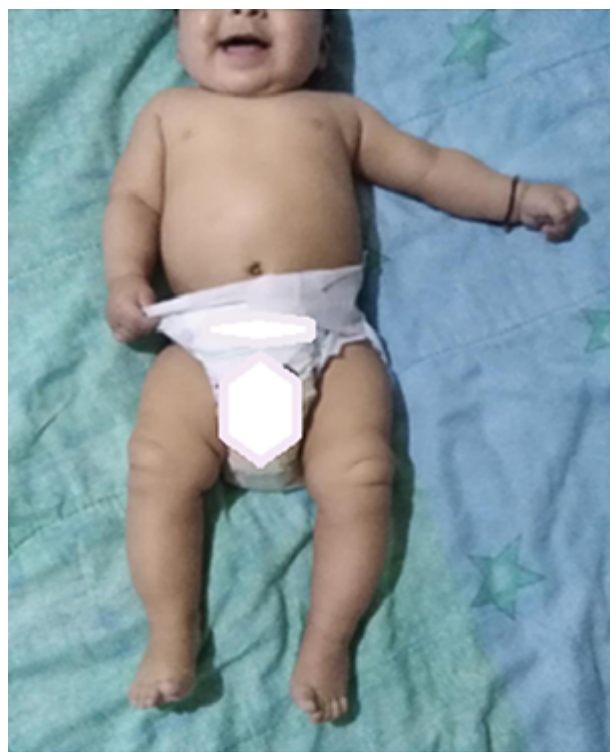

**Figure 3.** Favorable clinical outcome of a child with hyperextension of the knees after management with physical therapy at 5 months.

Source: Document obtained during the study.

## DISCUSSION

AMC can be a manifestation of several neuromuscular diseases. (6) The main joints affected by this condition are the feet, knees, hips, waist and elbows, (7,8) and its etiology ranges from monogenic diseases to environmental factors that affect the mother or the fetus, including infections, drugs, oligohydramnios, trauma and structural abnormalities of the uterus. (9)

Fetal movements are of great importance for the development of the joints and periarticular tissue since their absence can lead to fibrosis and joint contractures. (10,11) Regarding the latter aspect, it should be noted that the severity of the contractures is mainly determined by the moment in which they appear; thus, the most severe and disabling contractures will occur if movement decreases in the first months of gestational age. (4)

Ultrasound monitoring during prenatal assessment can be a useful tool; (9) although its sensitivity for the detection of specific abnormalities requiring specialized care can range from 8.3% to 74.4%, its positive predictive value for major malformations is 90.4%. (12) At this point, it is important to mention that 75% of AMC cases are not diagnosed before birth because the ultrasonographic technique requires observing fetal movements for a long time and they are not evident until the 16<sup>th</sup>-18<sup>th</sup>

week of gestation. (2,13) Diagnostic tests should examine the pulmonary and renal systems as some conditions may overlap with AMC due to sporadic, syndromic, neurogenic, myopathic, and metabolic causes. (13)

As mentioned above, there are two types of AMC, namely, amyoplasia, or distal arthrogryposis, which have 10 different types based on the 2009 Bamshad classification; (2,14) (Table 2) amyoplasia is the most common form of AMC. It is not associated usually with genetic disorders, and is characterized by an atrophic muscle tissue that is replaced by fatty and fibrous tissue; in addition, it may involve all four limbs in a symmetrical pattern and the shoulders are generally rotated and adducted internally, the lower limbs and hips are dislocated, the knees are extended, and the feet are equinovarus (as in the present case). It should be noted that the case described here is atypical since it did not involve all four limbs but only the lower limbs.

**Table 2. Classification of distal multiple congenital arthrogryposis according to Bamshad.**

Classification	Clinical features	Gen	Locus
Distal arthrogryposis type 1	Camptodactyly and clubfoot	<i>TPM2</i>	9p13.3
Distal arthrogryposis type 2A (Freeman-Sheldon syndrome)	Contractures of the fingers and toes, kyphosis, scoliosis, and whistling face.	<i>MYH3</i>	17p13.1
Distal arthrogryposis type 2B (Sheldon-Hall syndrome)	Features similar to distal type 1 and type 2A with distal joint contractures in the limbs, triangular face, downward slanting palpebral fissures, small mouth and high-arched palate	<i>TNNI2</i> <i>TNNT3</i> <i>MYH3</i> <i>TMP2</i>	11p15.5 11p15.5 17p13.1 9p13.3
Distal arthrogryposis type 3 (Gordon syndrome)	Short stature, cleft palate and palatoschisis	<i>PIEZO2</i>	18p11.22-p11.21
Distal arthrogryposis type 4	Contractures and severe scoliosis	Not mapped out	-
Distal arthrogryposis type 5	Limitation of eye movement (ophthalmoplegia), ptosis and strabismus	<i>PIEZO2</i>	18p11.22-p11.21
Distal arthrogryposis type 6	Sensorineural hearing loss	Not mapped out	-



Table 2. Classification of distal multiple congenital arthrogryposis according to Bamshad. (continued)

Classification	Clinical features	Gen	Locus
Distal arthrogryposis type 7	Trismus- pseudocamptodactyly, short stature and shortened paralyzed muscles	<i>MYH8</i>	17p13.1
Distal arthrogryposis type 8	Autosomal dominant multiple pterygium syndrome	<i>MYH3</i>	17p13.1
Distal arthrogryposis type 9 or Beals syndrome	Congenital contractural arachnodactyly, phenotypes similar to those of Marfan syndrome, but without cardiovascular abnormalities	<i>FBN2</i>	5q23.2
Distal arthrogryposis type 10	Congenital plantar contractures	Assigned to the <i>2q</i> gene	2q31.3-q32.1

Source: Own elaboration based on Bamshad *et al.* (14)

Patients with suspected AMC and corpus callosum agenesis, lissencephaly, ventriculomegaly, microcephaly or cerebellar vermis aplasia require fetal MRI for the correct diagnosis of brain disease. (9) Similarly, in order to guide AMC classification, differential diagnosis and give advice to the family, a complete physical assessment should be performed at birth. It must include neurological and affected joint examination; identification of limb contractures (most frequent finding in AMC patients and found in 67% of cases diagnosed prenatally); (15) electrophysiological studies; muscle and nerve biopsy; and gene sequencing (3,7).

AMC is related to over 400 specific medical conditions and over 350 genes are involved in its development. (7) The majority (70-85%) of patients present with associated neurological alterations, which usually have a genetic origin with autosomal recessive, autosomal dominant or X-linked mechanisms of inheritance; however, there are a large number of cases that are sporadic or idiopathic. (7,15) Thus, given the wide variety of clinical presentations and the considerable number of triggering mutations, determining the primary cause of a specific type of AMC is a challenge.

The therapeutic approach to AMC is based on surgical reconstructions, orthopedic manage-

ment, and physical and rehabilitative therapies for extended periods. (14) In this sense, it is important to know that the long-term prognosis of patients with this disease is favorable if there is an adequate multidisciplinary treatment that improves their quality of life. In this respect, Polania-Rodríguez *et al.* (11) demonstrated that patients who receive adequate treatment have a normal level of intelligence and have a more independent life in adulthood.

The literature only has three similar case reports in which patients received care with a multidisciplinary approach for their rehabilitation and orthopedic treatment. (5,10,11) This led to rethinking other differential diagnoses that might be worth including to guide readers to similar findings.

In this case, it is noteworthy that the deformities did not involve all four limbs and, therefore, did not fully fit into any of the existing classifications. In addition, the patient presented a favorable clinical course. Consequently, it is important to consider that the patient's condition could also be explained by an isolated congenital dislocation of the knee, or by an AMC-associated dislocation. (16-18)

Likewise, the patient presented with some clinical features compatible with the alternative diagnosis of congenital knee dislocation, such

as joint instability, reduction of dislocation with snap or piston, muscle retraction (knee quadriceps, hip adductors), restricted range of motion (hip abduction) and presence of skin folds or grooves, (18) which were more noticeable after achieving complete improvement (Figure 3).

Congenital dislocation of the knee is a rare condition (1 case per 100 000 live births) (17) and is easily diagnosed in the first hours of life. Usually, physical examination is sufficient to observe the marked hyperextension of the knee in contrast to the habitual position in flexion, although a radiography can support the diagnosis. At this point, it is worth clarifying that knee involvement is common in AMC disorders, ranging from soft tissue contractures to subluxation and dislocation; specifically, knee problems can be found in up to 38-90% of amyoplasia cases. (19)

The treatment for AMC and congenital knee dislocation is the same, and the recommendations for physical therapy described above should be maintained for 4-8 weeks; depending on the case, a splint and even surgery may be indicated if therapy fails. (16)

## CONCLUSIONS

Antenatal suspicion, thorough physical examination and differential diagnosis are of vital importance to achieve a satisfactory clinical course in AMC patients; this allows providing proper management, minimizing diagnostic errors, avoiding unnecessary procedures, and performing effective and timely treatment with outstanding results. It should be noted that for the optimal and accurate management of this condition, specialties such as pediatrics, orthopedics, physiatry, neurology and genetics should be involved.

## ETHICAL CONSIDERATIONS

This case report was prepared after obtaining the informed consent of the patient's parents and the approval of the ethics committee of the hospital where the child was treated.

## CONFLICT OF INTEREST

None stated by the authors.

## FUNDING

None stated by the authors.

## ACKNOWLEDGEMENTS

None stated by the authors.

## REFERENCES

1. **Smith C, Parboosingh JS, Boycott KM, Bönnemann CG, Mah JK, Lamont RE, et al.** Expansion of the GLE1-associated arthrogryposis multiplex congenita clinical spectrum. *Clin Genet.* 2017;91(3):426-30. <http://doi.org/f9n7hk>.
2. **Ma L, Yu X.** Arthrogryposis multiplex congenita: classification, diagnosis, perioperative care, and anesthesia. *Front Med.* 2017;11(1):48-52. <http://doi.org/dtcv>.
3. **Valdés-Flores M, Casas-Avila L, Hernández-Zamora E, Kofman S, Hidalgo-Bravo A.** Characterization of a group unrelated patients with arthrogryposis multiplex congenita. *J Pediatr (Rio J).* 2015;92(1):58-64. <http://doi.org/dtcw>.
4. **Álvarez-Quiroz P, Yokoyama-Rebollar E.** Abordaje clínico y diagnóstico de la artrogriposis. *Acta Pediatr Mex.* 2019;40(1):44-50.
5. **Azbell K, Dannemiller L.** A Case Report of an Infant with Arthrogryposis. *Pediatr Phys Ther.* 2015;27(3):293-301. <http://doi.org/dtcz>.



6. **Lowry RB, Sibbald B, Bedard T, Hall JG.** Prevalence of multiple congenital contractures including arthrogryposis multiplex congenita in Alberta, Canada, and a strategy for classification and coding. *Birth Defects Res Part A Clin Mol Teratol.* 2010;88(12):1057-61. <http://doi.org/dv7rmp>.
7. **Ahmed AA, Skaria P, Safina NP, Thiffault I, Kats A, Taboada E, et al.** Arthrogryposis and pterygia as lethal end manifestations of genetically defined congenital myopathies. *Am J Med Genet A.* 2017;176(2):359-67. <http://doi.org/gdbnq6>.
8. **Hoff JM, Loane M, Gilhus NE, Rasmussen S, Daltveit AK.** Arthrogryposis multiplexa congenita: An epidemiologic study of nearly 9 million births in 24 EUROCAT registers. *Eur J Obstet Gynecol Reprod Biol.* 2011;159(2):347-50. <http://doi.org/bp7cz7>.
9. **Binkiewicz-Glinska A, Wierzba J, Szurowska E, Ruckeman-Dziurdzinska K, Bakula S, Sokolów M, et al.** Arthrogryposis multiplex congenita - multidisciplinary care - including own experience. *Dev period Med.* 2016;20(3):191-6.
10. **Binkiewicz-Glinska A, Sobierajska-Rek A, Bakula S, Wierzba J, Drewek K, Kowalski IM, et al.** Arthrogryposis in infancy, multidisciplinary approach: case report. *BMC Pediatr.* 2013;13(1):184. <http://doi.org/gbd665>.
11. **Polania-Rodríguez M, Nájera-Ruano S, Lamshing-Salinas P.** Artrogriposis múltiple congénita: presentación de un caso. *An Med (Mex).* 2016;61(4):286-90.
12. **Nakling J, Backe B.** Routine ultrasound screening and detection of congenital anomalies outside a university setting. *Acta Obstet Gynecol Scand.* 2005;84(11):1042. <http://doi.org/b2rnmq>.
13. **Haliloglu G, Topaloglu H.** Arthrogryposis and fetal hypomobility syndrome. *Handb Clin Neurol.* 2013;113:1311-9. <http://doi.org/f4tq9z>.
14. **Bamshad M, Van Heest AE, Pleasure D.** Arthrogryposis: A review and update. *J Bone Joint Surg Am.* 2009;91(Suppl 4):40-6. <http://doi.org/c8n844>.
15. **Skaria P, Dahl A, Ahmed A.** Arthrogryposis multiplex congenita in utero: radiologic and pathologic findings. *J Matern Neonatal Med.* 2019;32(3):502-11. <http://doi.org/dtqgk>.
16. **Rampal V, Mehrafshan M, Ramanoudjame M, Seringe R, Glorion C, Wicart P.** Congenital dislocation of the knee at birth - Part 2: Impact of a new classification on treatment strategies, results and prognostic factors. *Orthop Traumatol Surg Res.* 2016;102(5):635-8. <http://doi.org/f836x9>.
17. **Mottershead NJ, Patel UD, Reynolds P.** Congenital dislocation of the knee. *Arch Dis Child Fetal Neonatal Ed.* 2012;97(5):F352. <http://doi.org/dtgn>.
18. **Mehrafshan M, Wicart P, Ramanoudjame M, Seringe R, Glorion C, Rampal V.** Congenital dislocation of the knee at birth - Part I: Clinical signs and classification. *Orthop Traumatol Surg Res.* 2016;102(5):631-3. <http://doi.org/dtgm>.
19. **Lampasi M, Antonioli D, Donzelli O.** Management of knee deformities in children with arthrogryposis. *Musculoskelet Surg.* 2012;96(3):161-9. <http://doi.org/f4jgd5>.