

Unilateral perineal hernia surgery. Case report

P. S. Nakaza¹ , A. C. Rodrigues Silva¹ , A. L. Alves de Brucker¹ ,
D. Mesquita Grangeiro¹ , P. U. Carnauba Vicente² ,
J. Cirqueira dos Santos³ , D. Carvalho Viana³ 

Recibido: 12/05/2021. Aprobado: 11/02/2022

ABSTRACT

Perineal hernia results from weakening and/or the inability of the pelvic diaphragm to support the rectal wall, promoting caudal displacement of abdominal or pelvic organs in the perineum. Unneutered male dogs aged between 7 and 10 years are the most affected, being rare in females. The main clinical signs are unilateral or bilateral swelling of the perineal region, associated or not with tenesmus, dysuria, urinary and/or fecal incontinence, anuria and pain during defecation. The diagnosis is based on clinical history, anamnesis, physical examination, and complementary tests such as radiography and ultrasound. Clinical treatment can be done in some cases, but surgical intervention is required to resolve the problem. The present work aims to report the case of a patient treated at the FullPet Veterinary Clinic in Guarulhos, São Paulo, Brazil, a 7-year-old male Yorkshire canine, unneutered, weighing 4.5 kg. The same was submitted to surgery by the traditional method of suture with nylon thread and enteropexy. When there was recurrence, surgical reintervention was necessary to correct the hernia using a polypropylene mesh.

Keywords: dog, hernia, surgery, recurrence

Cirugía unilateral de hernia perineal. Reporte de caso

RESUMEN

La hernia perineal resulta del debilitamiento y/o incapacidad del diafragma pélvico para sostener la pared rectal, lo que promueve el desplazamiento caudal de los órganos abdominales o pélvicos en el perineo. Los perros machos no castrados de entre 7 y 10 años son los más afectados, siendo raro en las hembras. Los principales signos clínicos son tumefacción unilateral o bilateral de la región perineal, asociada o no a tenesmo, disuria, incontinencia urinaria y/o fecal, anuria y dolor durante la defecación. El diagnóstico se basa en la historia clínica, la anamnesis, el examen físico y pruebas complementarias como la radiografía simple y la ecografía. El tratamiento clínico se puede hacer en algunos casos,

¹ Universidade Guarulhos (UNG).

² Clínica Veterinária Full Pet 24 horas, Guarulhos, São Paulo.

³ Núcleo de Estudos Morfofisiológicos Avançados (NEMO), Universidade Estadual da Região Tocantina do Maranhão (UEMASUL); Programa de Pós-Graduação em Ciência Animal (PPGCA) da Universidade Estadual do Maranhão (UEMA).

* Corresponding author: dieob@bol.com.br

pero se requiere una intervención quirúrgica para resolver el problema. El presente trabajo tiene como objetivo relatar el caso de un paciente atendido en la Clínica Veterinaria FullPet de Guarulhos, São Paulo, Brasil, un canino Yorkshire macho de 7 años, sin castrar, con un peso de 4,5 kg. Fue intervenido quirúrgicamente por el método tradicional de sutura con hilo de nylon y enteropexia. Cuando hubo recidiva, fue necesaria la reintervención quirúrgica para corregir la hernia mediante una malla de polipropileno.

Palabras clave: perro, hernia, cirugía, recaída.

INTRODUCTION

Anatomically, the perineum is the area of the body that caudally covers the pelvis, and surrounds the anal and urogenital canals (Conci 2017). Named as pelvic diaphragm, this characterizes the main structure of the perineum, being composed of the coccygeus muscles, levator ani, external and internal sphincter (König 2011; Fossum 2014). Perineal hernia is the result of weakness and/or rupture of the muscles and fasciae that make up the pelvic diaphragm, allowing the caudal displacement of abdominal or pelvic organs to the perineum. (Aronson 2017). Its exact cause is still unknown and poorly understood, but it has been proposed to be related to male hormones, exertion and congenital or acquired muscle weakness or atrophy (Fossum 2014), as well as constipation, hyperplastic prostate diseases, recurrent rectopathies, and chronic tenesmus (Bojrab 1981; Silva *et al.* 2019). In 20% to 50% of cases, the hernia is bilateral (Barreau, 2008) and the dilatation is usually ventrolateral to the anus. (Bellenger and Cafield 2007; Brito 2020). The objective of this work is to report a case of perineal hernia in a male dog and to emphasize the clinical-surgical management performed for this type of condition.

MATERIALS AND METHODS

A 7-year-old male Yorkshire breed dog was admitted at the FullPet Veterinary

Clinic in Guarulhos-SP, weighing 4.5 kg. In the anamnesis, the tutor reported that the patient had dyschesia, swelling next to the anus, normorexia, normodipsia and normuria. On physical examination, an aspect of a bag was palpated in the left perineal region with accumulation of feces, mucous membranes were normocolored, non-invasive blood pressure: 110/80 mmHg, respiratory rate: 25 rpm heart rate: 104 bpm and temperature: 38.2 °C.

After performing the abdominal ultrasound, a slightly enlarged spleen and an enlarged prostate were identified, with dimensions of approximately 3.29 cm longitudinal axis x 2.54 cm transverse axis (figure 1).

RESULTS

According to the history and clinical findings, the diagnosis of perineal hernia was established, which may be secondary to prostatic alteration, evident on ultrasound. The suggestion was to perform an orchiectomy surgery, with the aim of possible treatment for the reduction of the prostate and surgical correction of perineal hernia. After accepting the surgical procedure, the owner brought the animal for preoperative examinations. On physical examination, the mucous membranes were of normal color, adequate hydration, no pain on abdominal palpation, NDN lymph nodes (nothing noteworthy), left

unilateral perineal hernia. The pre-surgical complementary tests performed were blood count, urea, creatinine, ALT, AST, GGT, AF, electrocardiogram and chest x-ray. (LL/VD) (figure 2). The owner was informed about the possibility of recurrence that after the surgical procedure.

The animal underwent surgery and intramuscularly acepromazine was administered at a dose of 0.05 mg/kg, combined with tramadol 4 mg/kg as pre-anesthetic medication. Propofol was used at a dosage of 4 mg/kg intravenously and inhalation maintenance with isoflurane for anesthetic

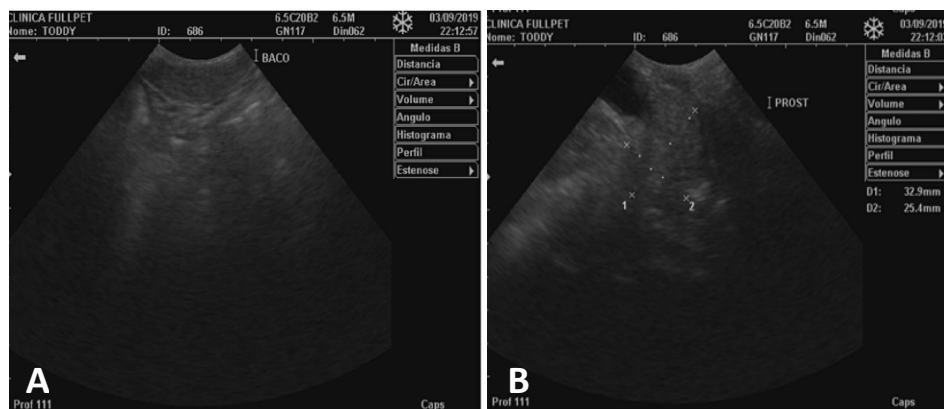

FIGURE 1. Ultrasound images. (A) Ultrasonography of the spleen, with enlarged dimensions; (B) ultrasonography of the prostate, with enlarged dimensions.

Source: Fullpet Veterinary Clinic.

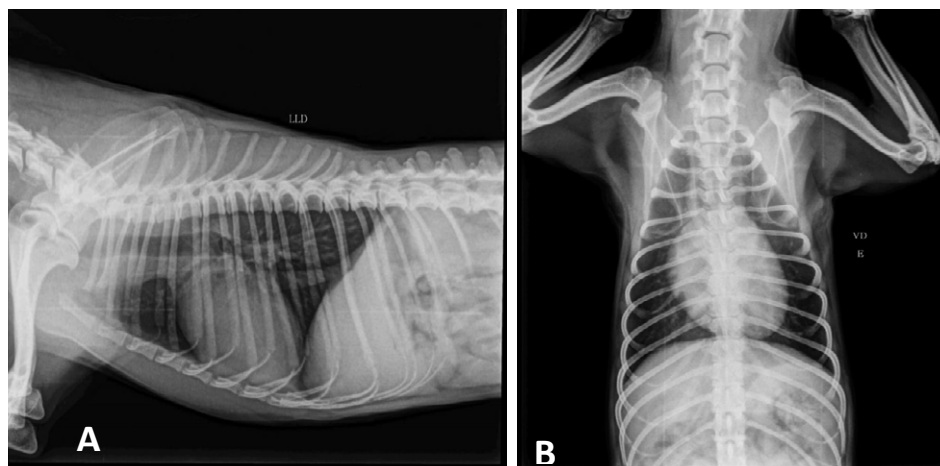

FIGURE 2. Thoracic x-ray. (A) Chest X-ray (LL), without alterations. (B) Chest X-ray (RV), without alterations.

Source: Fullpet Veterinary Clinic.

induction. The surgical technique used was herniorrhaphy sutures with nylon thread to correct the hernia. An incision was made at the caudal edge of the obturator internus muscle, which was elevated from the ischial surface using a periosteal elevator. Muscle elevation cannot proceed beyond the rim of the obturator foramen to avoid injuring the corresponding vessels and nerves. The tendon of the muscle was incised in its condensed portion, where it begins its lateral passage along the body of the ischium, taking care not to injure the sciatic nerve. The muscle was dorsally elevated and transposed over the hernia. The initial suture was performed between the external anal sphincter muscle, sacrotuberous ligament and the gluteal fascia as dorsally as possible to obtain a surface which could be sutured to the apex of the obturator internus muscle. The caudolateral edge of the muscle flap was sutured to the caudomedial apex of

the caudal gluteal artery and the sciatic nerve. The caudomedial edge of the muscle flap was sutured to the external anal sphincter muscle. It is important to point out that all suture threads were positioned as described and later sawed, because in this way it was possible to introduce the threads properly. Then, the suture of the subcutaneous and skin was performed.

After the procedure, the animal recovered well (figure 3) and was released home.

Nine days after the procedure, the owner returned with the animal and reported normorexia, normodipsia, normuria and normochesia. On physical examination, normal colored mucous membranes, adequate hydration, no pain on abdominal palpation, lymph nodes (DNN), temperature 38.3° C were observed. The surgical wound presented good healing, requesting a return after 7 days to remove the stitches.

The patient came for the removal of the stitches, but 9 days after the removal the

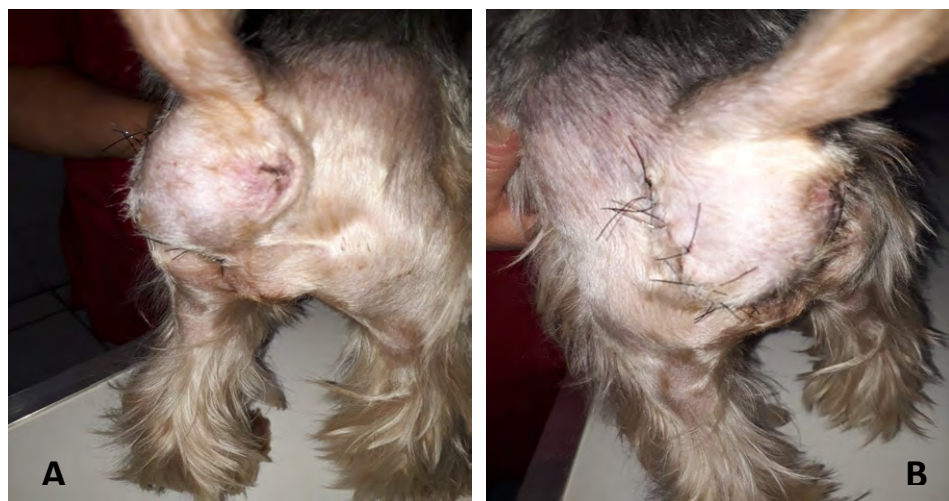

FIGURE 3. Post surgical hernia perineal region. (A) Right LD side view; (B) left lateral view (LE). Source: Fullpet Veterinary Clinic.

animal presented recurrence, with a rectal prolapse as illustrated (figure 4). It grew where the herniorrhaphy was performed. Complementary tests were requested to investigate the cause of the hernia: TSH, free T4, total T4, T3, fructosamine and glycated hemoglobin. The results of the exams were within the reference values, so the animal was sent again for surgery, for mesh placement (hernia correction). The patient was again directed to the surgical field for preoperative evaluation. The use of biocompatible materials for surgical treatment for the correction of perianal hernia was chosen. The material chosen for the procedure was polypropylene mesh.

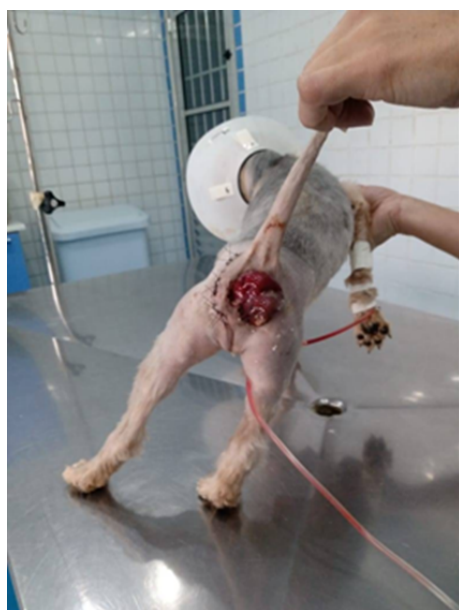

FIGURE 4. Anal prolapse in dog after perineal hernia repair surgery.

Source: Fullpet Veterinary Clinic.

For investigating the sample, a surgical procedure of exploratory laparotomy was performed. Presence of splenomegaly was found and enteropexy was performed.

In the postoperative period, the animal had a urethral tube and liquid food to prevent prolapse recurrence. The animal was released after 10 days of surgery with home medications: benzoylmetronidazole 1.5 ml BID + neodexa cream.

Upon return for stitch removal, the tutor reported that the animal was active, with normoesthesia, normorexia, normodipsia, normuria, and surgical wound showing good healing. Abdominal ultrasound was requested for follow-up and peristalsis and continued intestinal mobility were observed. Two months after the operation, the animal already presented shaped stools, with no difficulty in defecating. After three months, the animal was released with solid food and medical discharge.

DISCUSSION

According to the report, in the anamnesis, the owner reports that the patient has dyschesia, swelling next to the anus, normorexia, normodipsia and normuria. On physical examination, the left perineal region is palpated with accumulation of feces, the mucous membranes are normocolored, non-invasive blood pressure: 110/80 mmHg, respiratory rate: 25 rpm heart rate: 104 bpm and temperature: 38.2° C. As a prevention method used to decrease the chances of recurrence and possibly as a treatment for a reduced prostate, orchiectomy surgery is recommended. This procedure is commonly performed in veterinary practice, which helps to prevent pathologies, and in addition to prevention, it is also a method adopted for possible treatments of pathologies of reproductive origin (Oliveira *et al.* 2010). Testicular and scrotal neoplasms, orchitis, epididymitis, trauma, or abscesses are primary indications for this procedure. As

stated in the literature, prostatic hypertrophy, prostatitis, cryptorchidism, perianal adenoma, and perineal hernia are seen as an indication for orchiectomy, serving as prevention and adjunct treatment of these pathologies (Towle 2012; Crane 2014).

The increased perineal volume in the case of the patient in this study may have an undetermined cause. According to Penaforte Junior *et al.* (2015) and Assumpção (2016), approximately 97% of cases occur in male dogs and, of these, 95% in non-orchiectomized dogs. This can be explained according to the fragility of the insertions of the levator ani muscle in the male, and the pressure caused by the prostate which, when hypertrophied, causes an extra pressure load on the pelvic diaphragm muscles (Serafini *et al.* 2011). The actual cause of muscle weakness is still unknown, but some factors have been proposed, such as neurogenic or senile muscle atrophy, enlarged prostate, myopathies, and hormonal changes (Rahal 2005; Machado *et al.* 2020). The pelvic diaphragm represents the main structure of the perineum, which is formed by the levator ani muscles, external anal sphincter, coccygeus, and internal anal sphincter (König 2011; Fossum 2014). Perineal hernia is caused by the separation and weakening of the muscles and fascia that are part of the formation of the pelvic diaphragm; the muscular pelvic diaphragm that supports the rectal wall, which deflects causing pelvic and/or abdominal contents to bulge (Bellenger and Canfield 2007).

Perineal hernia is described as a low-prevalence condition that affects animals over 7 years of age. (Bellenger and Canfield 2007; Assumpção 2016). The profile of the patient described in this report perhaps fits both the age group and the reproductive status because it is an uncastrated animal,

according to the broad classification investigated by Fernandes (2019). There are also reports of genetic predispositions in dogs of the German Shepherd, Boxer, Collie, Poodle, Daschund and Pekingese breeds (Assumpção 2016; Silva *et al.* 2019).

During the evaluation, in the examination of the patient, it is possible to observe the growth in terms of volume in the left lateral region of the anus. After performing the abdominal ultrasound, a slightly enlarged spleen and prostate were identified. The normal sonographic appearance of the prostate in the dog is very variable in shape and texture, depending on age, sexual status (neutered or intact) and history of previous prostate disease. As with shape and texture, the echogenicity of the prostate can vary, being slightly more echogenic than the spleen (Junior 2012; Moresco and Gonçalves, 2019).

The animal mentioned in this report underwent surgery with the following pre-anesthetic medication: acepromazine at a dose of 0.05 mg/kg, combined with intramuscular tramadol 4 mg/kg. For anesthetic induction, propofol with a dosage of 4 mg/kg was used intravenously and inhalation maintenance with isoflurane. Brito (2020) used midazolam, at a dose of 0.5 mg/kg, by intravenous access, propofol, at a dose of 3mg/kg, and ketamine at a dose of 1 mg/kg, they were used for induction, both were used for the intravenous access in the case of a patient with correction of perineal hernia.

Among the techniques used to correct this condition, the use of biocompatible materials has grown in small animal surgery, such as the use of bovine pericardium (Marques *et al.* 2015), peritônio bovino (Bastos *et al.* 2005), equine pericardium (Zerwes *et al.* 2011), natural latex (Paulo *et al.* 2005), and polypropylene fabric

(Rego *et al.* 2016; Ferraz *et al.* 2017). In the correction of the hernia of this patient, the surgical technique used was the traditional suture with nylon thread. Surgical techniques frequently used in pelvic diaphragm reconstruction include the traditional suturing method, also known as anatomic replacement, transposition of the obturator internus muscle, with or without section of the muscle tendon; the transposition of the superficial gluteal muscle and the transposition of the obturator internus muscle combined with the transposition of the superficial gluteal muscle.

25 days after undergoing the surgical procedure and post-operative evaluation returns, the patient returned to the clinic with recurrence due to anal prolapse, presented an increase where the herniorrhaphy was performed, which consists of the replacement of the contents of the hernia sac in its normal place. Possible postoperative complications include wound infection, fecal incontinence, tenesmus, rectal prolapse and sciatic nerve paralysis (Ribeiro, 2010; Moreira *et al.* 2020). Relapses usually occur in animals with more severe preoperative signs and in those with bilateral involvement. Complementary tests were requested to investigate the cause of the hernia: TSH, free T4, total T4, T3, fructosamine and glycated hemoglobin. These tests aim to evaluate the amount of hormones available in the bloodstream for possible use by tissue organs, to assess whether hormone production is within the standards to provide energy for metabolic activities. These tests aim to evaluate the amount of hormones available in the bloodstream for possible use by tissue organs, to assess whether hormone production is within the standards to provide energy for metabolic activities.

The material chosen for the correction procedure was the polypropylene mesh. The use of the mesh is more viable both for its low cost and for the response in the correction of hernias. As it is woven with monofilament thread and interspersed with pores, it allows the infiltration of fibroblasts and also stimulates and allows the production of collagen, which offers a less aggressive inflammatory response. According to Silva *et al.* 2019, the polypropylene mesh still has an inexpressible level of reactivity, low potential for bacterial adhesion and even when placed in a highly contaminated environment, the mesh accepts full incorporation by granulation tissue. In this way, the material will remain in place for an indefinite period, which guarantees the fundamental and necessary mechanical barrier to prevent the animal from having a hernia recurrence again after this surgical correction.

CONCLUSION

The technique, traditional suture with nylon thread, associated with orchiectomy is a possible method of treatment for the case of perineal hernia reported in a dog, and may be indicated for routine use of this type of problem. The most frequent clinical signs are tenesmus, constipation, and perineal swelling. For an adequate and accurate diagnosis, the physical examination must include rectal palpation, and radiographic and ultrasound examinations may also be necessary, as in this case. In cases of recurrence, complementary methods are used to correct the hernia, such as the use of polypropylene mesh, which proved to be more viable due to its low cost and the response in the correction of hernias, allowing the infiltration of fibroblasts, that stimulates and allows the production of collagen.

CONFLICT OF INTEREST

The authors declare that there is no conflict of interest.

ACKNOWLEDGMENTS

Coordination for the Improvement of Higher Education Personnel (CAPES), Maranhão Foundation for Support to Scientific and Technological Research and Development (FAPEMA), National Council for Scientific and Technological Development (CNPq).

FUNDING SOURCES

This investigation took place with the authors' own resources.

REFERENCES

- Aronson LR. 2017. Rectum Anus Perineum. In: Tobias KM, Johnston SA. *Veterinary surgery: small animal*. 2nd Ed. St. Louis: Elsevier Saunders. pp. 4821-4947.
- Assumpção TCA. 2016. Estudo crítico retrospectivo das técnicas de herniorrafia perineal em cães. Dissertação (Mestrado) – Faculdade de Medicina Veterinária e Zootecnia, Universidade de São Paulo. Available in: <http://www.teses.usp.br/teses/disponiveis/10/10137/tde-17102016-145508/>.
- Barreau P. 2008. Perineal hernia: three steps in one surgery: pexy, sterilisation, repair. In: The 33rd World Congress in Small Animal Veterinary Medicine–WSAVA (Dublin, Ireland). 1 CD ROM.
- Bastos ELS, Fagundes DJ, Taha MO, Novo NF, Silvado RAB. 2005. Peritônio bovino conservado na correção de hérnia ventral em ratos: uma alternativa para tela cirúrgica biológica. *Rev. Col. Bras. Cir.* 32(5):256-260. <https://doi.org/10.1590/S0100-69912005000500007>.
- Bellenger CR, Cafield RB. 2007. Hérnia perineal. In: Slatter DBV. *Manual De Cirurgia De Pequenos Animais*. 3 ed. Manole.
- Bojrab MJ, Toomey A. 1981. Perineal herniorraphy. *Compendium on continuing education for the practising veterinarian*. 8:8-15.
- Brito KCD. 2020. Relatório de estágio curricular obrigatório em medicina veterinária: Universidade de Caxias do Sul. Área do conhecimento de ciências da vida curso de medicina veterinária, clínica médica e cirurgia de pequenos animais. Available in: <https://repositorio.ucs.br/11338/6596>.
- Conci FK. 2017. Estudo retrospectivo de herniorrafia perineal realizadas em cães. *Hospital de clínicas veterinárias da UFRGS*.
- Crane SW. 2014. Orquiectomia de testículos descidos e retidos no cão e no gato. In: Bojrab MJ, Waldron DR, Toombs JP. 2014. *Técnicas atuais em cirurgia de pequenos animais*. 5 ed. Editora Tenton NewMedia. pp. 540-545.
- Ferraz REO, Rodrigues IR, Macedo HJR, Albuquerque AH, Feitosa AS, Freitas VML, Oliveira ALA. 2017. Hérnia perineal complicada com envolvimento de intestino e bexiga em cão: Relato de caso. *PUBVET*. 11(9):882-888. Doi: [10.22256/PUBVET.V11N9.882-888](https://doi.org/10.22256/PUBVET.V11N9.882-888).
- Fernandes K. 2019. Programa de residência em medicina veterinária tratamento cirúrgico e manejo de complicações relacionadas a hérnia perineal em um cão. Universidade do Estado de Santa Catarina. Lages, SC.
- Fossum TW. 2014. *Cirurgia de pequenos animais*. Elsevier brasil, são Paulo. 4 ed.
- Junior ACCL. 2012. Aspectos ultrassonográficos e citopatológicos das prostatopatias em 52 cães. *Biotemas*. 25(1):137-149. <https://doi.org/10.5007/2175-7925.2012v25n1p137>
- König HE. 2011. Anatomia Topográfica. In: König HE, Liebich HG. *Anatomia Dos Animais Domésticos*. 4^a Ed. Artmed. pp. 667- 727.
- Marques DRC, Russo C, Ibañez JF. 2015. Utilização de pericárdio bovino conservado em glicerina 98% na herniorrafia perineal em cães–relato de 12 casos. *Arq. Ciênc. Vet. Zool. UNIPAR*. 18 (3):185-190. <https://doi.org/10.25110/arqvet.v18i3.2015.5540>
- Moreira S, Silva FL, Silva CRA, Ferreira ASHCA, Chaves LDCS, Santos LP. 2020. Hérnia perineal bilateral em uma gata: relato de caso. *Pubvet*.

- 14:128. [https://doi.org/ 10.31533/pubvet.v14n1a499.1-4](https://doi.org/10.31533/pubvet.v14n1a499.1-4)
- Moresco BN, Gonçalves GF. 2019. Digital radiography and ultrasonography in evaluation of the canine prostate. *Semina: ciências agrárias*. 40(2):677-686. <https://doi.org/10.5433/1679-0359.2019v40n2p677>
- Oliveira KM, Muzzi LAL, Torres BBJ, Alves EGL, Sampaio GR, Muzzi RAL. 2010. Estudo comparativo entre três técnicas abertas de orquiectomia em gatos. *Acta scientiae veterinariae*. 38: 177-183.
- Paulo NM, Silva MAM, Conceição M. 2005. Biomembrana de látex natural (*Hevea brasiliensis*) com polilisina a 0,1% para herniorrafia perineal em um cão. *Acta Scientiae*. 33:79-82.
- Penaforte Junior MA, Aleixo GAS, Maranhão FECB, Andrade LSS. 2015. Hérnia perineal em cães: revisão de literatura. *Medicina veterinária (UFRPE)*. 9(1):26-35.
- Rahal M. 2005. Hérnia perineal em cães. *Ciência rural*. 35(5): 1220-1228. <https://doi.org/10.1590/S0103-84782005000500040>.
- Rego RO, Henrique FV, Felipe GC, Medeiros LKG, Araujo SB, Júnior AGO, Alves AP, Neto JMC, Neto PIN. 2016. Tratamento cirúrgico da hérnia perineal em cães pela técnica de elevação do músculo obturador interno e reforço com cartilagem auricular suína ou tela de polipropileno. *Revista Brasileira De Medicina Veterinária*. 38:99-107.
- Ribeiro J. 2021. Hérnia perineal em cães: avaliação e resolução cirúrgica. *Revista lusófona de ciência e medicina veterinária Faculdade de Medicina Veterinária – ULHT*. 3:2-9.
- Serafini GMC, Guedes RL, Müller DCM, Schossler JE. 2011. Hérnia perineal pós parto em cadela. *Revista científica eletrônica de medicina veterinária*. 9(19):1-13.
- Silva HF, Ferraz REO, Silva MC, Vago PB. 2019. Correção de hernia perianal em cão utilizando tela de polipropileno. *Ciência Animal*. 29(4):135-144.
- Towle HA. 2012. Testes and Scrotum. In: Tobias KM, Johnston SA. *Veterinary Surgery Small Animal*. Elsevier. pp.1903-1916.
- Zerwes MBC, Stopiglia AJ, Matera JM, Fantoni DT, Sterman FA, Lacerda PMO. 2011. Avaliação do tratamento cirúrgico da hérnia perineal em cães com o reforço de membrana de pericárdio equino preservado em glicerina a 98%. *Braz. J. Vet. Res. Anim. Sci*. 48(3):220-227. <https://doi.org/10.11606/S1413-95962011000300006>.

Forma de citación del artículo:

Satie Nakaza P, Rodrigues Silva AC, Alves de Brucker AL, Mesquita Grangeiro D, Carnauba Vicente PU, Cirqueira dos Santos J, Carvalho Viana D. 2022. Unilateral perineal hernia surgery. Case report. *Rev Med Vet Zoot*. 69(3):325-333. <https://doi.org/10.15446/rfmvz.v69n3.103809>